



Chris Root, MD NRP

EMS Fellow
Dept of Emergency Medicine
Univ New Mexico Health Sciences Center

Disclosure

Dr. Root, faculty for this educational event, has received an educational grant from the National Association of EMS Physicians and the Stryker Corporation. All relevant financial relationships have been mitigated.

Goals

- -Understand the pathophysiology of headaches
- -Recognize different types of headaches
- -Recognize high risk features of headaches

What is your differential for headache?



Primary vs Secondary Headaches

Primary:

Tension

Cluster

Migraine

Secondary:

Trauma

Infection

Vascular

ICP

Toxicity

Assessment

History

Vitals

Neuro exam

- -Cincinnati/LAMS
- -Walk them if possible
- -Finger to nose

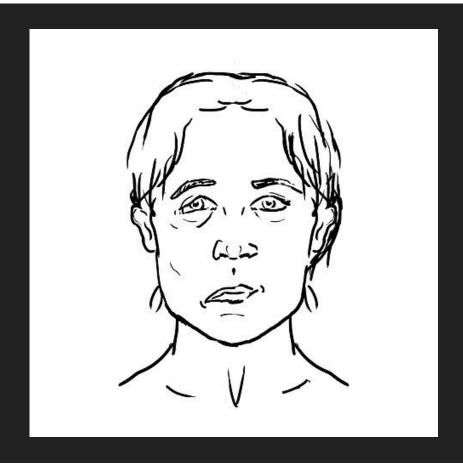

Treatment

Oxygen

Fluids

Pain meds

Avoid Opiates

-Acetaminophen or low dose keatmine are ideal

Antiemetics

Fluids

Tension Headache

Most common type of headache "Band like pain"



Cluster Headache

More common in men and smokers

Attacks come in clusters

Pressure behind one eye +/- tearing

Tx is O2



Migraine

1 in 8 Americans

Aura

Nausea/vomiting

Photophobia



Traumatic Causes of Headache

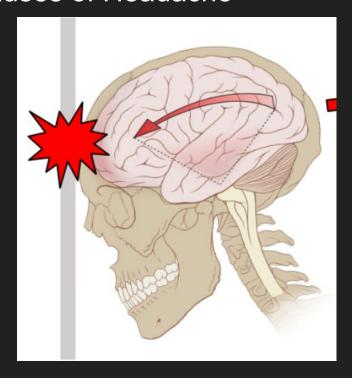

Concussion

Blow to head

Confusion

Headache

Nausea/Vomiting

Post-concussive symptoms can last for weeks

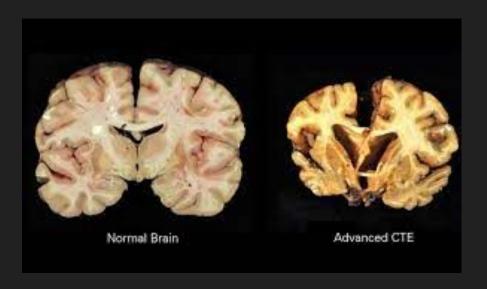

Subdural hematoma

Venous injury

- -Advanced age
- -Alcoholism
- -Anticoagulation

Can accumulate slowly

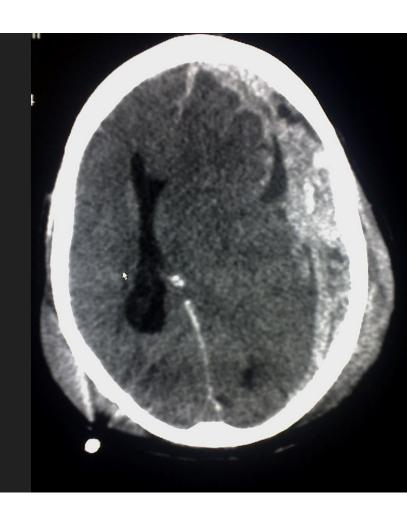

Traumatic Subarachnoid

Venous shear injury

Blood collects in the sulci

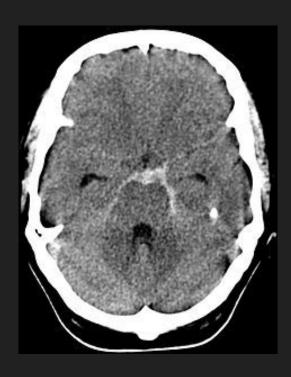

Infectious Causes of Headache

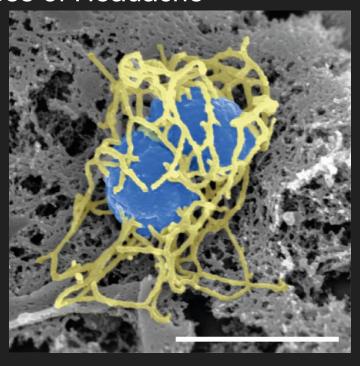

Sinusitis

Pressure in sinuses, congestion

Associated with allergies, cold symptoms

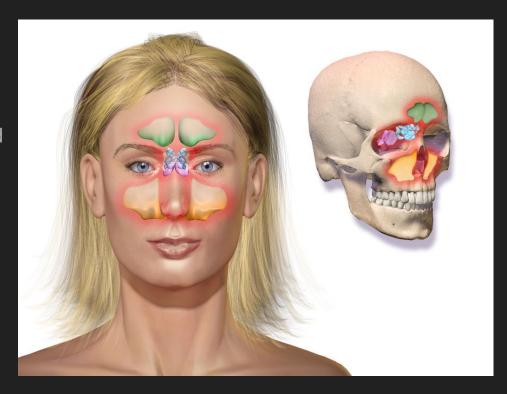

Meningitis

Can be viral, bacterial or fungal

Bacterial form is highly contagious

Headache +fever/rash= *PPE*

Can progress to septic shock, seizures

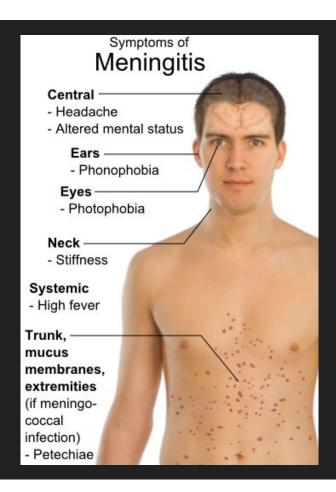

Vascular Causes of Headache

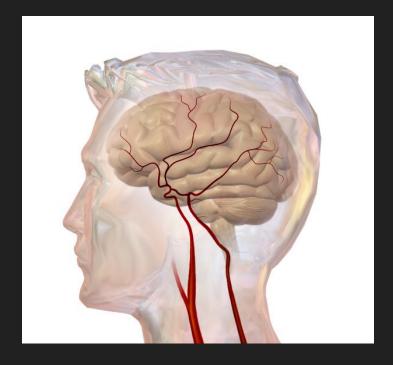

Spontaneous Subarachnoid

Worst headache of my life

Can lead to seizures, stroke symptoms

Usually young

Mortality approaches 40%

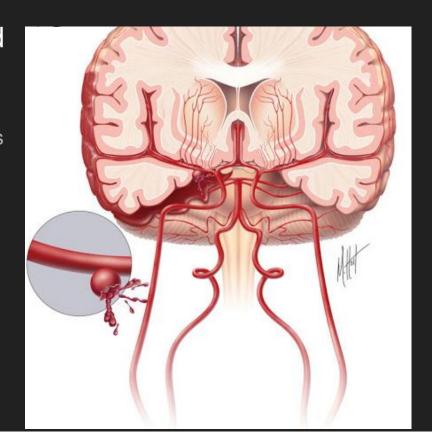

Temporal Arteritis

Inflammation of the Temporal Artery

Pain with chewing

Blurred vision

Tenderness to palpation

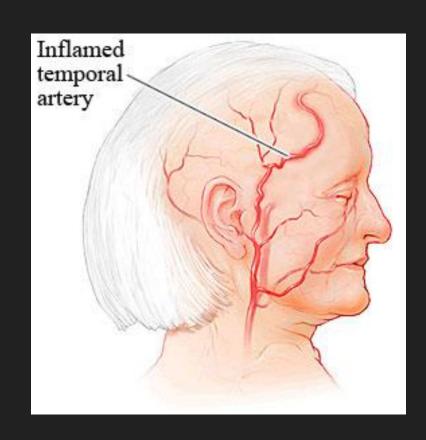

Carotid Artery Dissection

Symptoms: Headache, neck pain, vision changes, stroke symptoms.

Causes: Chiropractic manipulation, sports injuries, motor vehicle collisions, strangulation

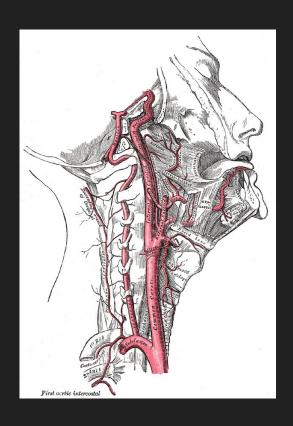

Dural Venous Sinus Thrombosis

Symptoms: Headache, vision changes, stroke symptoms

Risk factors: Clotting disorder, hormones, infections, trauma.

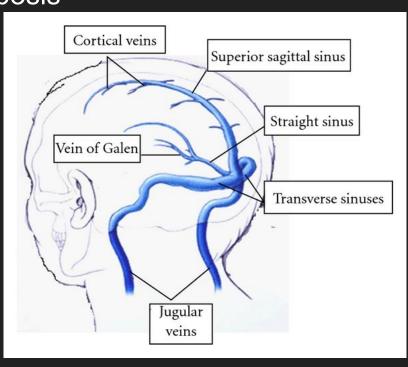

Intracranial Pressure

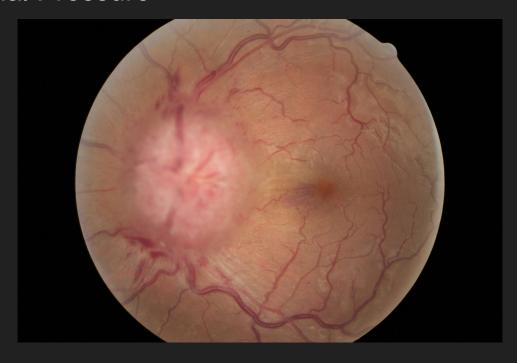

Tumors

Mass Effect

Most brain tumors are mets from elsewhere

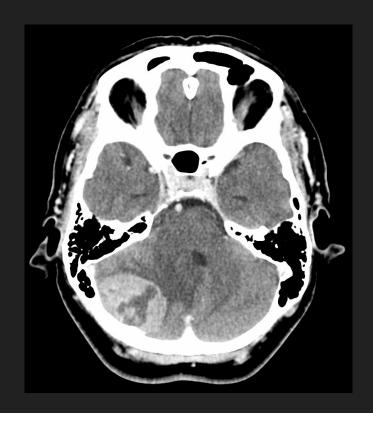

VP Shunt

Shunt can become clogged due to hardware issue or infection

Overdrainage can also cause headache

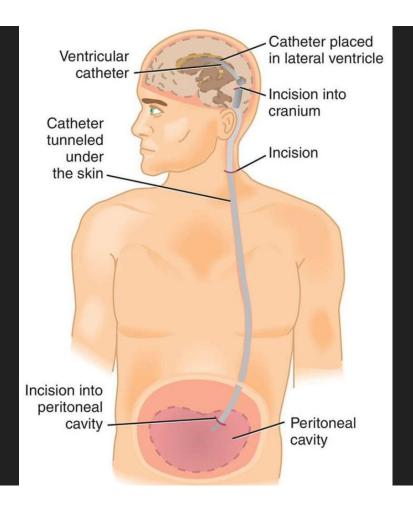

Preeclampsia

Hypertension is ALWAYS AN EMERGENCY in a pregnant patient.

Patients are at risk up to 12 weeks post-partum.

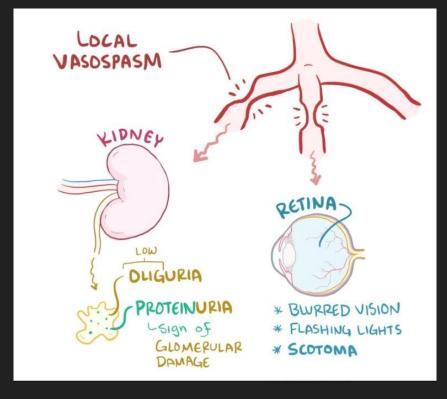

Two or more people at the same place with headaches?

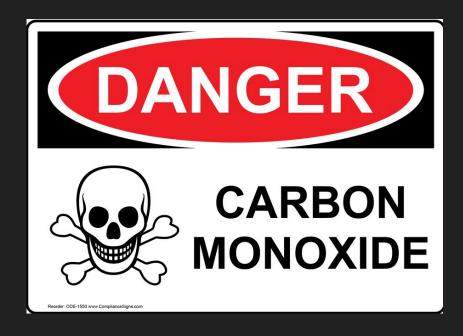

Primary vs Secondary Headaches

Primary:

Tension

Cluster

Migraine

Secondary:

Trauma

Infection

Vascular

ICP

Toxicity

Headache Red Flags

Thunderclap

Fever, Rash or LOC

Meningeal signs

New headache in pt with HIV or cancer

New or different aura

New onset headache in patients <10 or >50

Recent head trauma

Blood thinners



References and Further Reading

Jarvis JL, Johnson B, Crowe RP. Out-of-hospital assessment and treatment of adults with atraumatic headache. *Journal of the American College of Emergency Physicians Open.* 2020;1(1):17-23. doi:10.1002/emp2.12006

Queensland Ambulance Service Clinical Practice Guidelines: Neurologic/Headache https://www.ambulance.qld.gov.au/docs/clinical/cpg/CPG_Headache.pdf

Medic Mindset Podcast: Thinking Headache https://medicmindset.com/2019/06/17/thinking-headache/